

1/11

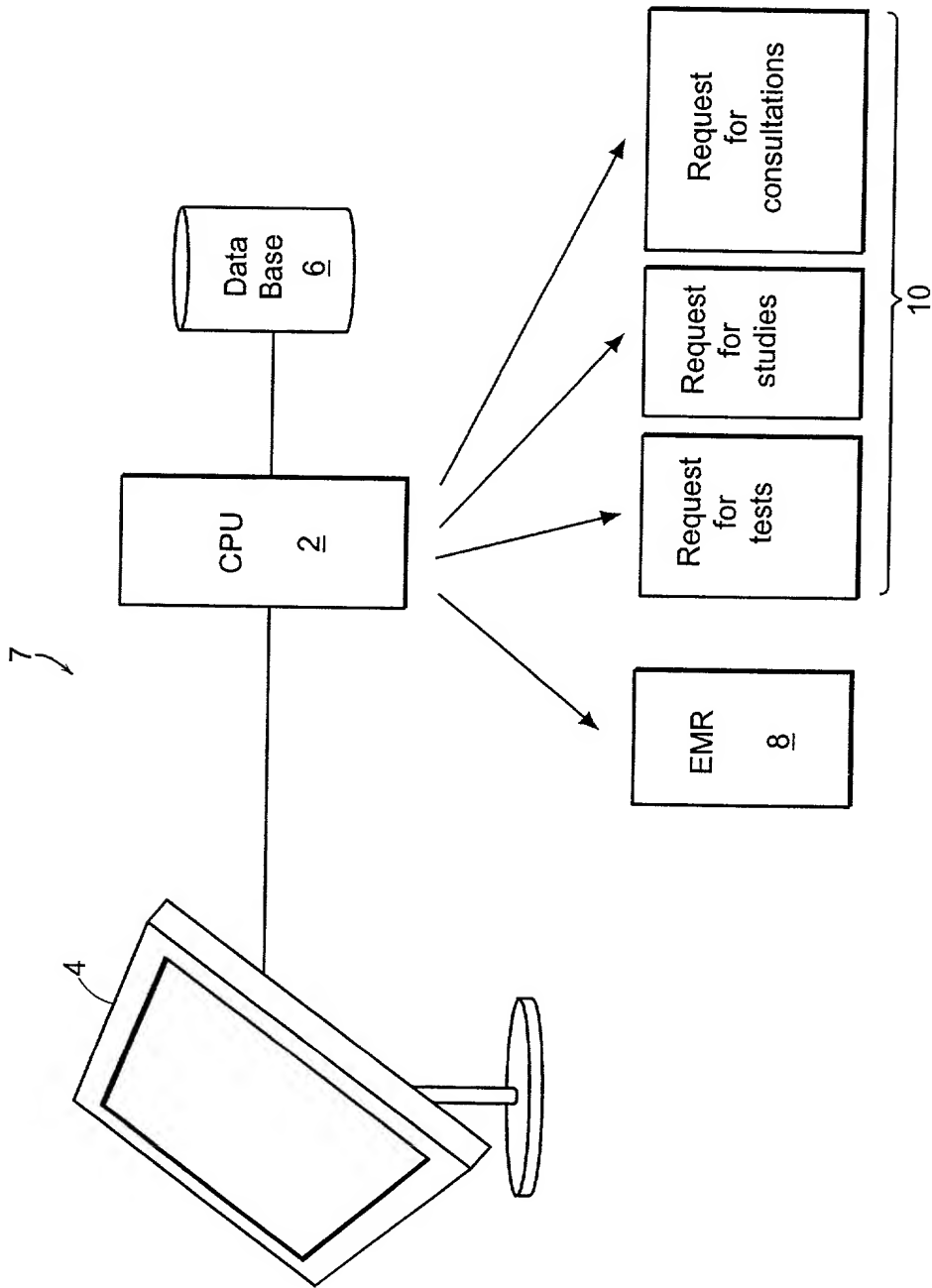

FIG. 1

2025-10-28 10:00



3/11

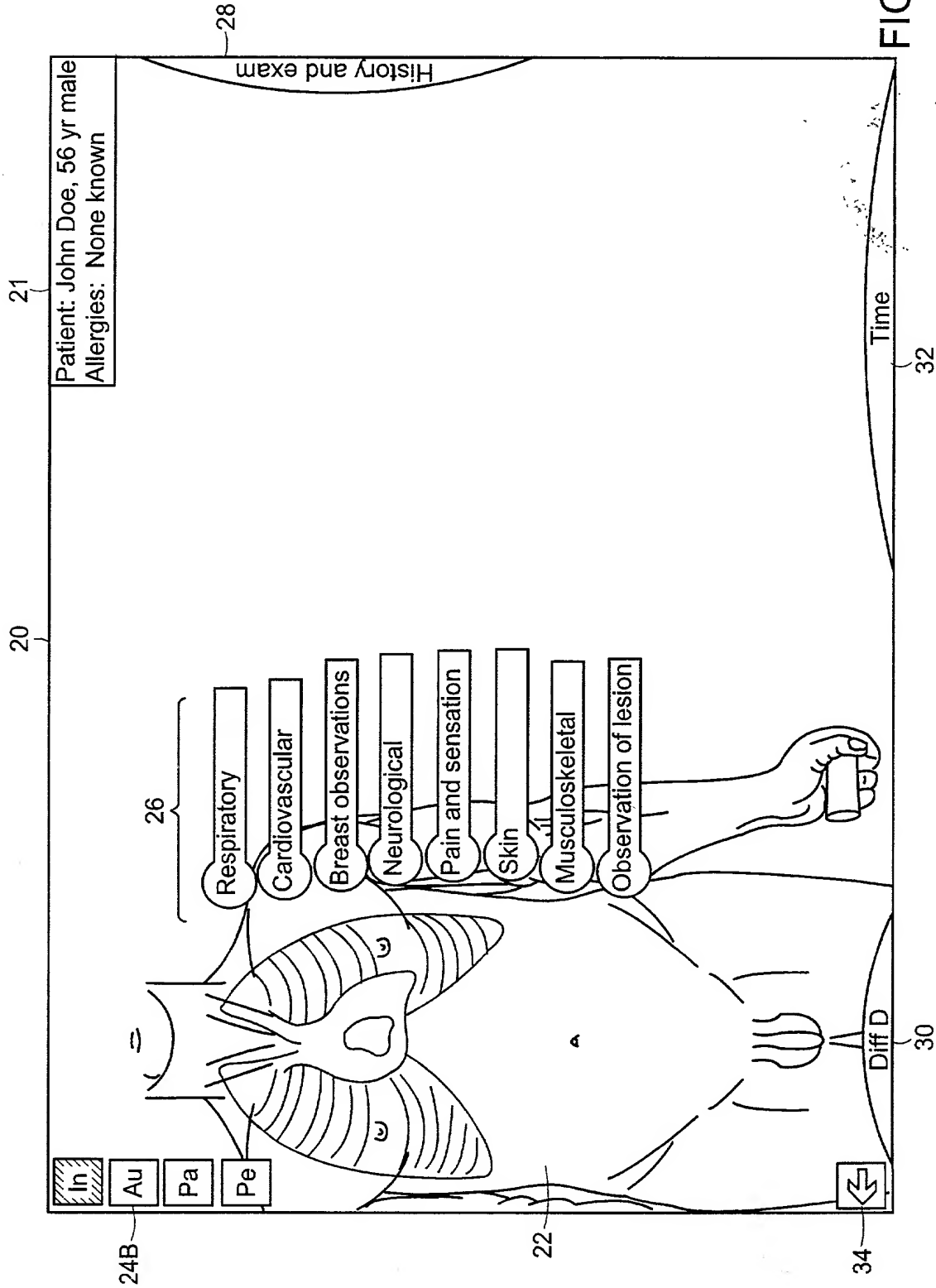

FIG 3

4/11

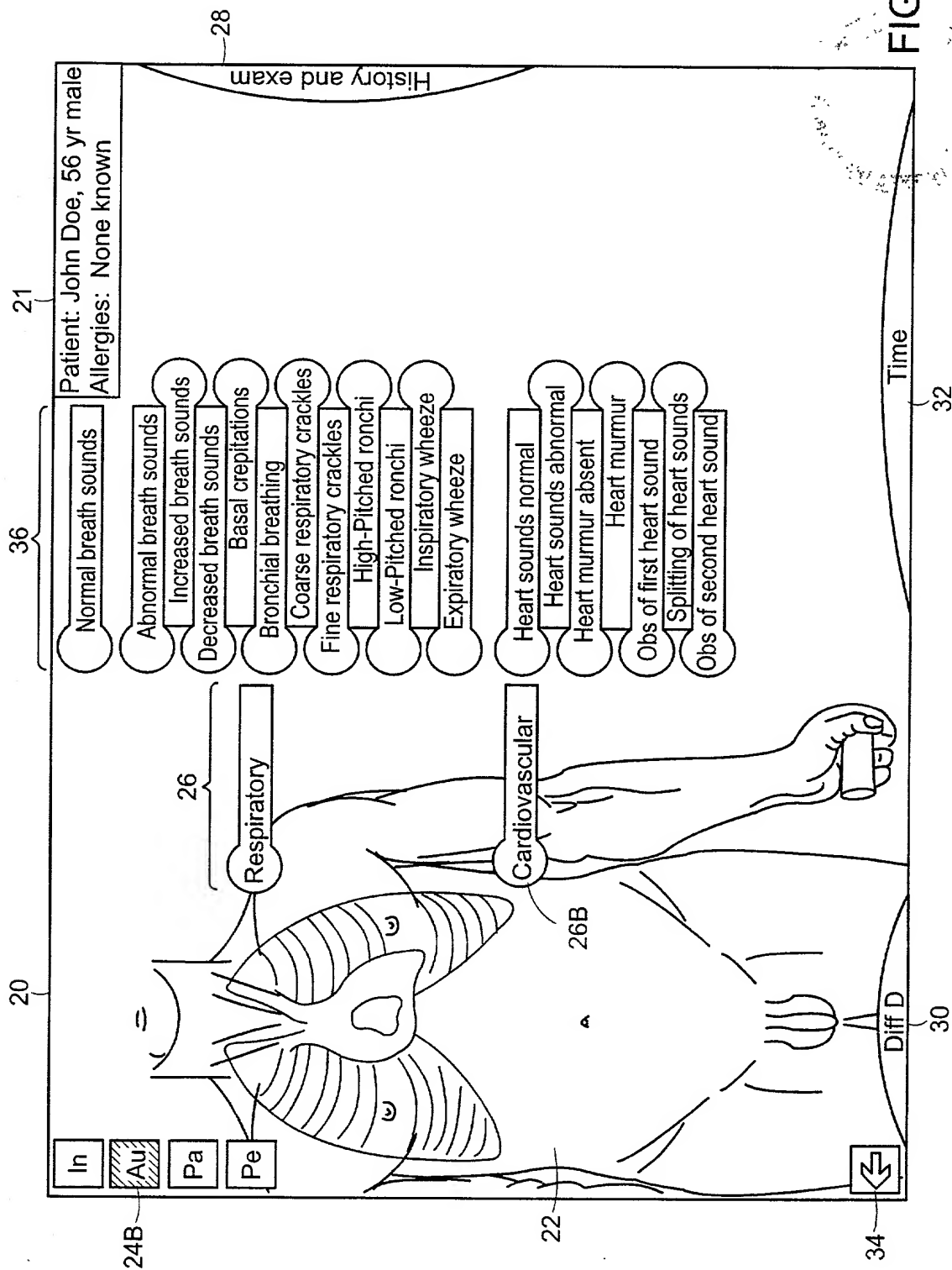

FIG. 4

FIG. 5



6/11

FIG. 6

36



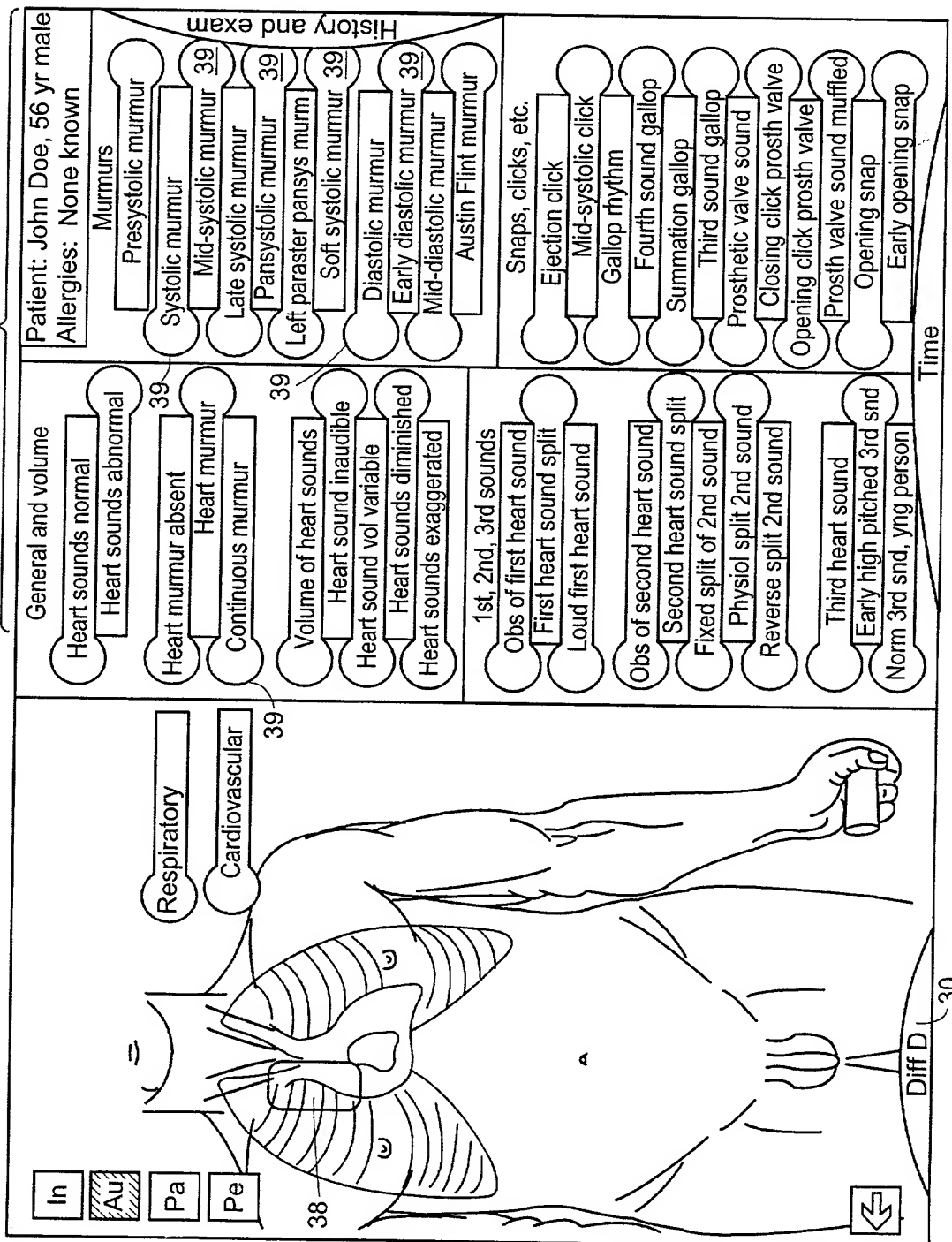

7/11

FIG. 7



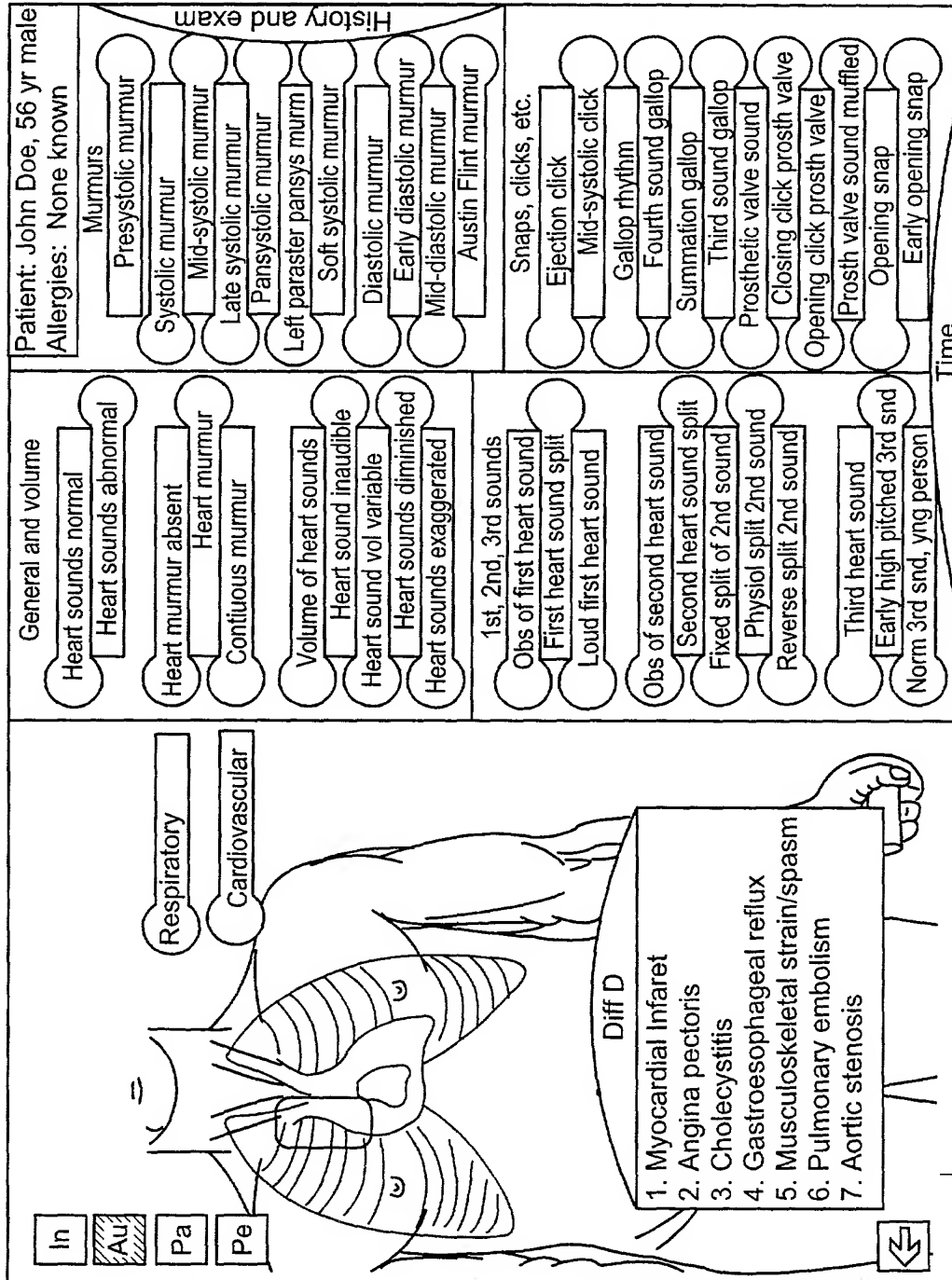

8/11

| | | | | | | | | | | | | | | | | | | | | | |
|---|------------|--|--|---|--|------------|---|------------|---|------------|--------|------------|--------|------------|---|------------|----------------------------|------------|-----------------------|------------|------|
| <div style="display: flex; justify-content: space-between;"> <div> <div style="border: 1px solid black; padding: 2px; margin-bottom: 2px;">In</div> <div style="border: 1px solid black; padding: 2px; margin-bottom: 2px;">Au</div> <div style="border: 1px solid black; padding: 2px; margin-bottom: 2px;">Pa</div> <div style="border: 1px solid black; padding: 2px;">Pe</div> </div> <div> </div> <div> <div style="border: 1px solid black; padding: 2px; margin-bottom: 2px;">C</div> <div style="border: 1px solid black; padding: 2px;">Diff D</div> </div> </div> | | Patient: John Doe, 56 yr male Allergies: None known | History overview: Chest pain on exertion for the last two years. Now chest pain for the past 1 hour. No previous history of heart diseases. <div style="text-align: center;"><u>42A</u></div> | <div style="text-align: center;">42</div> <table border="1"> <tr> <td>General: Normal general appearance. In obvious pain.</td> <td><u>42B</u></td> </tr> <tr> <td>Head: Normal appearance. Normal cranial nerve exam.</td> <td><u>42C</u></td> </tr> <tr> <td>Neck: No lymph node swelling. Normal examination.</td> <td><u>42D</u></td> </tr> <tr> <td>Heart:</td> <td><u>42E</u></td> </tr> <tr> <td>Lungs:</td> <td><u>42F</u></td> </tr> <tr> <td>Abdomen: Painless. Normal bowel sounds.</td> <td><u>42G</u></td> </tr> <tr> <td>Limbs: Normal examination.</td> <td><u>42H</u></td> </tr> <tr> <td>Pelvis: Not examined.</td> <td><u>42I</u></td> </tr> </table> | General: Normal general appearance. In obvious pain. | <u>42B</u> | Head: Normal appearance. Normal cranial nerve exam. | <u>42C</u> | Neck: No lymph node swelling. Normal examination. | <u>42D</u> | Heart: | <u>42E</u> | Lungs: | <u>42F</u> | Abdomen: Painless. Normal bowel sounds. | <u>42G</u> | Limbs: Normal examination. | <u>42H</u> | Pelvis: Not examined. | <u>42I</u> | Time |
| General: Normal general appearance. In obvious pain. | <u>42B</u> | | | | | | | | | | | | | | | | | | | | |
| Head: Normal appearance. Normal cranial nerve exam. | <u>42C</u> | | | | | | | | | | | | | | | | | | | | |
| Neck: No lymph node swelling. Normal examination. | <u>42D</u> | | | | | | | | | | | | | | | | | | | | |
| Heart: | <u>42E</u> | | | | | | | | | | | | | | | | | | | | |
| Lungs: | <u>42F</u> | | | | | | | | | | | | | | | | | | | | |
| Abdomen: Painless. Normal bowel sounds. | <u>42G</u> | | | | | | | | | | | | | | | | | | | | |
| Limbs: Normal examination. | <u>42H</u> | | | | | | | | | | | | | | | | | | | | |
| Pelvis: Not examined. | <u>42I</u> | | | | | | | | | | | | | | | | | | | | |

FIG. 8

9/11

In

Au

Pa

Pe

Hair

Ear, Nose, Throat

Respiratory

Cardiovascular

Breast observations

Neurological

Pain and sensation

Nail

Skin

Musculoskeletal

Observation of lesion

General observation

History and exam

Patient: John Doe, 56 yr male

Allergies: None known

C

Diff D

Time

| | | | |
|-----------|----|-------------|--------|
| 46 | 48 | 50 | 52 |
| Started | 7 | 9 | Before |
| Ended | 8 | Minutes | After |
| Worsened | 4 | Hours | Ago |
| Improved | 5 | Days | |
| Increased | 1 | Weeks | |
| Decreased | 2 | Months | |
| Lasted | 0 | Years | |
| Started | 25 | minutes ago | |

FIG. 9

10/11

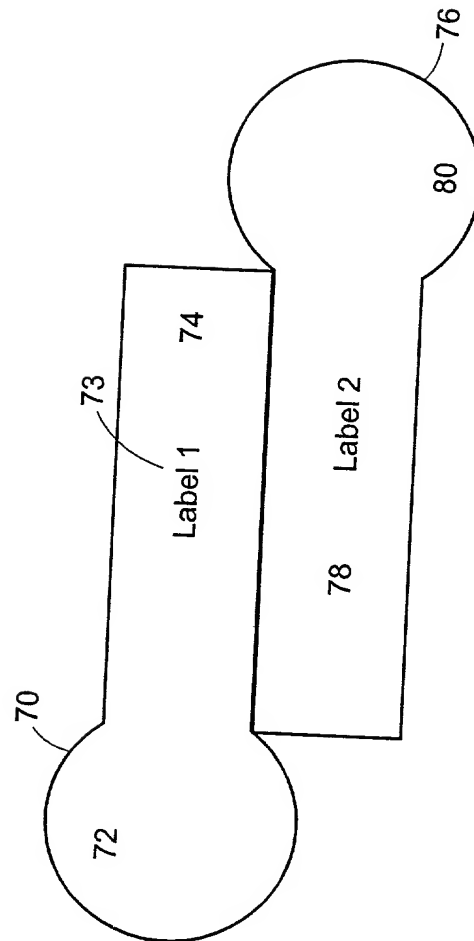

FIG. 10

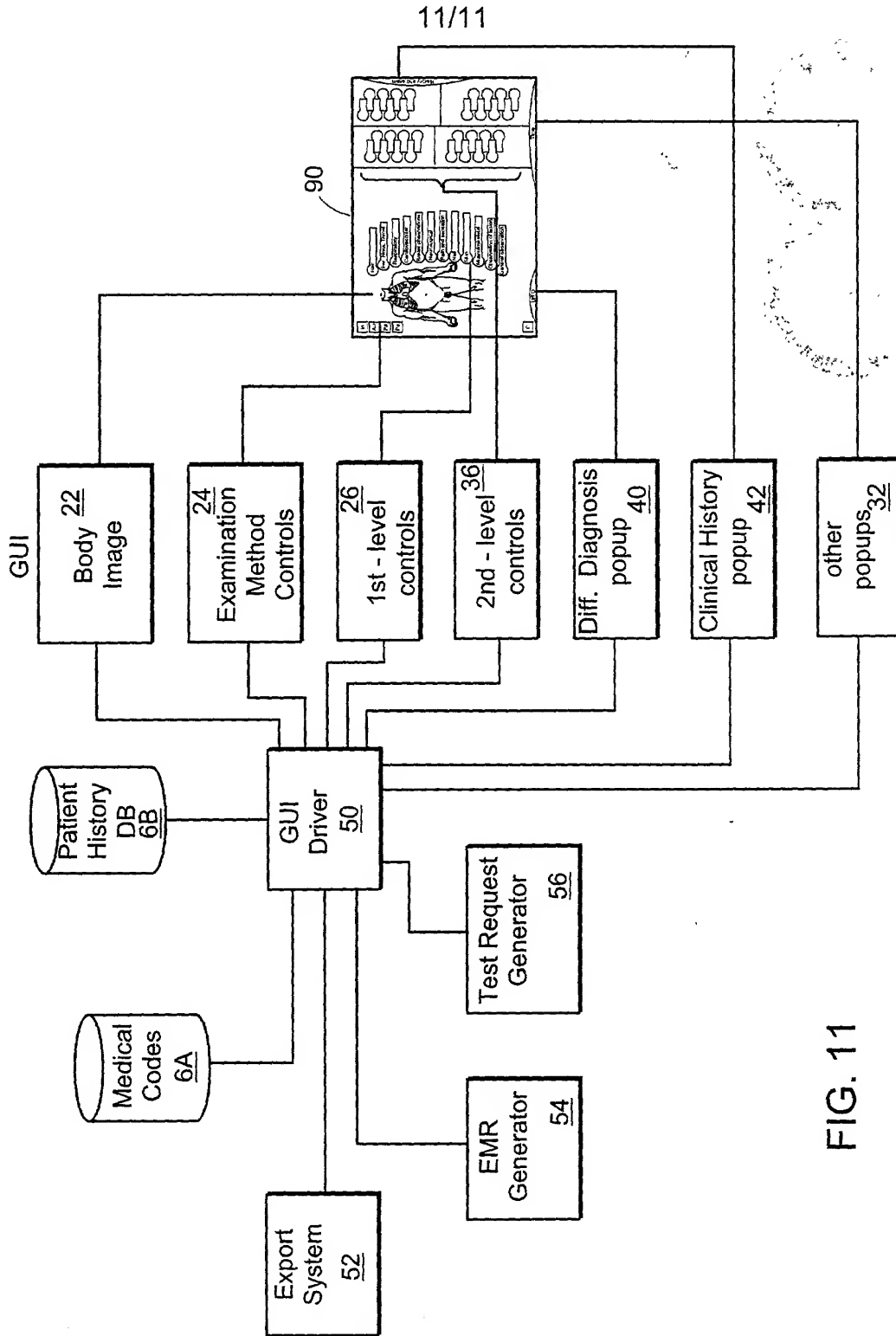

FIG. 11